

Oral Pathology Dept.



GPS Map Camera



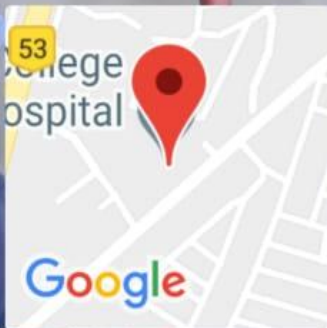

Amravati, Maharashtra, India

WQMV+G3Q, SRPF Colony, Amravati, Maharashtra

444602, India

Lat 20.933841°

Long 77.792753°

10/12/21 12:32 PM



GPS Map Camera



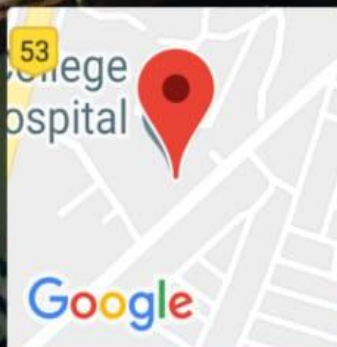

Amravati, Maharashtra, India

70 Dental college, SRPF Colony, Amravati,

Maharashtra 444602, India

Lat 20.93381°

Long 77.792768°

10/12/21 12:33 PM



GPS Map Camera



Amravati, Maharashtra, India

WQMV+G3Q, SRPF Colony, Amravati, Maharashtra

444602, India

Lat 20.9338°

Long 77.792694°

10/12/21 11:20 AM



GPS Map Camera



Amravati, Maharashtra, India

WQMV+G3Q, SRPF Colony, Amravati, Maharashtra

444602, India

Lat 20.933766°

Long 77.792684°

10/12/21 11:18 AM



Difference Between Serous And Mucous Acini

SEROUS ACINI	MUCOUS ACINI
• Cells are cuboidal in shape	• Cells are columnar in shape
• Large number of cells	• Small number of cells
• No central duct	• Central duct is present
• No central duct	• Central duct is present
• No central duct	• Central duct is present

V.Y.W.S. DE
AM
(NAINA)



Amravati, Maharashtra, India

70 Dental college, SRPF Colony, Amravati, Maharashtra

444602, India

Lat 20.933902°

Long 77.792763°

10/12/21 10:53 AM

GPS Map Camera